

# 3B Scientific

A worldwide group of companies

3B Scientific GmbH

Rudorffweg 8 • 21031 Hamburg • Germany

Tel.: + 49-40-73966-0 • Fax: + 49-40-73966-100

www.3bscientific.com • 3b@3bscientific.com

© Copyright 1986 / 1996 / 2000 for instruction manual and design of product:  
3B Scientific GmbH, Germany



4003177

A5/2, A11, A13 (1000025, 1000029, 1000033)-09/12-1



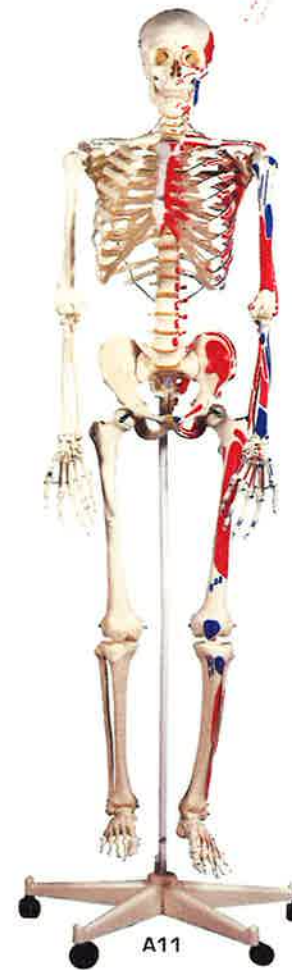

A11



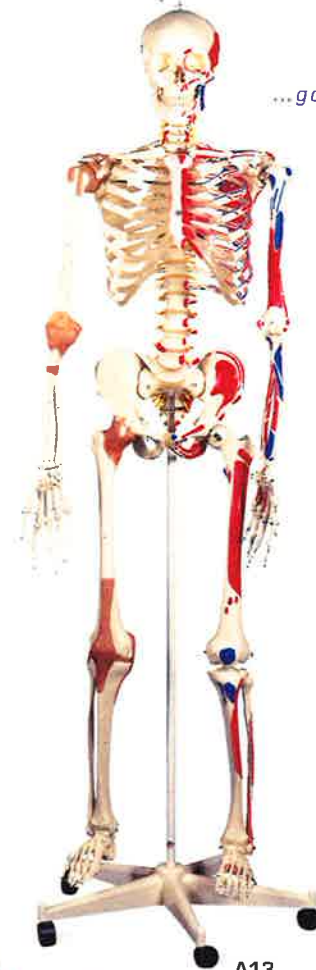

A13



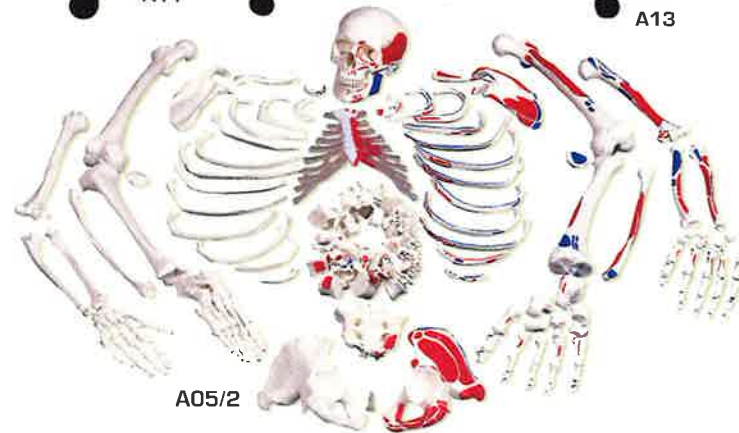

A05/2



...going one step further

**A05/2**  
(1000025)

**A11**  
(1000029)

**A13**  
(1000033)



# A05/2, A11, A13 (1000025, 1000029, 1000033)

## Latin

## English

OSSA / BONES / KNOCHEN / HUESOS / OSSOS / OS / OSSA

Cranium /Skull / Schädel / Cráneo / Crânio / Crâne / Cranio

### A05/2, A11, A13:

- 1 Diploe
- 2 Clivus
- 3 Fossa temporalis
- 4 Arcus zygomaticus
- 5 Fossa infratemporalis
- 6 Fossa pterygopalatina
- 7 Foramen jugulare
- 8 Foramen lacerum
- 9 Foramen palatinum majus
- 10 Fossa incisiva
- 11 Canalis incisivi
- 12 Septum nasi osseum
- 13 Apertura piriformis
- 14 Concha nasalis media
- 15 Foramen ethmoidale anterius
- 16 Foramen ethmoidale posterius
- 17 Fossa sacci lacrimalis
- 18 Fissura orbitalis superior
- 19 Fissura orbitalis inferior
- 20 Os occipitale
- 21 Foramen magnum
- 22 Sulcus sinus petrosi inferioris
- 23 Tuberculum pharyngeum
- 24 Squama occipitalis
- 25 Condylus occipitalis
- 26 Canalis condylaris
- 27 Canalis nervi hypoglossi
- 28 Incisura jugularis
- 29 Protuberantia occipitalis externa
- 30 Linea nuchalis suprema
- 31 Linea nuchalis superior
- 32 Linea nuchalis inferior
- 33 Protuberantia occipitalis interna
- 35 Sulcus sinus transversi
- 36 Sulcus sinus sigmoidei
- 37 Os sphenoidale
- 38 Sella turcica
- 39 Tuberculum sellae
- 40 Fossa hypophysialis
- 41 Dorsum sellae
- 42 Processus clinoides posterior
- 43 Sulcus caroticus
- 44 Ala minor ossis sphenoidalis
- 45 Canalis opticus
- 46 Ala major ossis sphenoidalis
- 47 Crista infratemporalis
- 48 Foramen rotundum

### A05/2, A11, A13:

- 1 Diploe
- 2 Clivus
- 3 Temporal fossa
- 4 Zygomatic arch
- 5 Infratemporal fossa
- 6 Pterygopalatine fossa
- 7 Jugular foramen
- 8 Foramen lacerum
- 9 Greater palatine foramen
- 10 Incisive fossa
- 11 Incisive canals
- 12 Bony nasal septum
- 13 Piriform aperture
- 14 Middle nasal concha
- 15 Anterior ethmoidal foramen
- 16 Posterior ethmoidal foramen
- 17 Fossa for lacrimal sac
- 18 Superior orbital fissure
- 19 Inferior orbital fissure
- 20 Occipital bone
- 21 Foramen magnum
- 22 Groove for inferior petrosal sinus
- 23 Pharyngeal tubercle
- 24 Squamous part of occipital bone
- 25 Occipital condyle
- 26 Condylar canal
- 27 Hypoglossal canal
- 28 Jugular notch
- 29 External occipital protuberance
- 30 Highest nuchal line
- 31 Superior nuchal line
- 32 Inferior nuchal line
- 33 Internal occipital protuberance
- 35 Groove of transverse sinus
- 36 Groove of sigmoid sinus
- 37 Sphenoid
- 38 Sella turcica
- 39 Tuberculum sellae
- 40 Hypophysial fossa
- 41 Dorsum sellae
- 42 Posterior clinoid process
- 43 Carotid sulcus
- 44 Lesser wing of sphenoid
- 45 Optic canal
- 46 Greater wing of sphenoid
- 47 Infratemporal crest
- 48 Foramen rotundum

## A05/2, A11, A13 (1000025, 1000029, 1000033)

49	Foramen ovale	49	Foramen ovale
50	Foramen spinosum	50	Foramen spinosum
51	Sulcus tubae auditivae	51	Sulcus of auditory tube
52	Processus pterygoideus	52	Pterygoid process
53	Lamina lateralis processu pterygoideus ossis sphenoidalis	53	Lateral plate of pterygoid process
54	Lamina medialis processu pterygoideus ossis sphenoidalis	54	Medial plate of pterygoid process
55	Hamulus pterygoideus	55	Pterygoid hamulus
56	Fossa pterygoidea	56	Pterygoid fossa
57	Canalis pterygoideus	57	Pterygoid canal
58	Os temporale	58	Temporal bone
59	Margo superior partis petrosae ossis temporalis	59	Superior border of petrosus part
60	Processus mastoideus	60	Mastoid process
61	Incisura mastoidea	61	Mastoid notch
62	Foramen mastoideum	62	Mastoid foramen
63	Canalis caroticus	63	Carotid canal
64	Canalis musculotubarius	64	Musculotubal canal
65	Tegmen tympani	65	Tegmen tympani
66	Eminentia arcuata	66	Arcuate eminence
67	Hiatus canalis nervi petrosi majoris	67	Hiatus for greater petrosal nerve
68	Sulcus nervi petrosi majoris	68	Groove for greater petrosal nerve
69	Impressio trigeminalis	69	Trigeminal impression
70	Sulcus sinus petrosi superioris	70	Groove for superior petrosal nerve
71	Porus acusticus internus	71	Internal acoustic opening
72	Processus styloideus	72	Styloid process
73	Foramen stylomastoideum	73	Stylomastoid foramen
74	Meatus acusticus externus	74	External acoustic opening
75	Processus zygomaticus	75	Zygomatic process
76	Fossa mandibularis	76	Mandibular fossa
77	Tuberculum articulare ossis temporalis	77	Articular tubercle of temporal bone
78	Os parietale	78	Parietal bone
79	Sutura coronalis	79	Coronal suture
80	Linea temporalis inferior	80	Inferior temporal line
81	Sulcus sinus sagittalis superioris	81	Groove for superior sagittal sinus
83	Os frontale	83	Frontal bone
84	Glabella	84	Glabella
85	Spina nasalis posterior	85	Posterior nasal spine
86	Processus frontalis	86	Fontal process
87	Crista frontalis	87	Frontal crest
88	Foramen caecum	88	Foramen caecum
89	Sinus frontalis	89	Frontal sinus
90	Os ethmoidale	90	Ethmoid
91	Lamina cribrosa ossis ethmoidalis	91	Cribiform plate of ethmoid
92	Crista galli	92	Crista galli
93	Concha nasalis inferior	93	Inferior nasal concha
94	Os lacrimale	94	Lacrimal bone
95	Os nasale	95	Nasal bone
96	Vomer	96	Vomer
97	Maxilla	97	Maxilla
98	Foramen infraorbitale	98	Infra-orbital foramen
99	Fossa canina	99	Canine fossa

## A05/2, A11, A13 (1000025, 1000029, 1000033)

### A05/2, A11:

- 157b Incisura trochlearis
- 157c Incisura radialis
- 157d Processus coronoideus

### A05/2, A11, A13:

- 157e Tuberositas ulnae
- 157f Caput ulnae
- 157g Circumferentia articularis
- 157h Processus styloideus ulnae
- 158 Radius

### A05/2, A11:

- 158a Caput radii
- 158b Collum radii

### A05/2, A11, A13:

- 158c Corpus radii

### A05/2, A11:

- 158d Circumferentia articularis

### A05/2, A11, A13:

- 158e Tuberositas radii
- 158f Incisura ulnaris
- 158g Processus styloideus radii
- 158h Facies articularis carpalis
- 158i Facies posterior
- 158k Facies anterior

### A05/2, A11, A13:

- 159 Os scaphoideum
- 160 Os lunatum
- 161 Os triquetrum
- 162 Os pisiforme
- 163 Os trapezium
- 164 Os trapezoideum
- 165 Os capitatum
- 166 Os hamatum
- 166a Hamulus ossis hamati
- 167 Ossa metacarpi I-V
- 167a Os metacarpale pollicis
- 168 Phalanx proximalis indicis
- 168a Basis phalangis
- 168b Corpus phalangis
- 168c Caput phalangis
- 168d Phalanx proximalis pollicis
- 168e Phalanx distalis pollicis
- 169 Phalanx media indicis
- 170 Phalanx distalis indicis

## Cingulum membri inferioris / Pelvic Girdle / Beckengürtel / Cinto pelvico / Ceinture pelvienne / Cinto pélvico / Cintura pelvica

### A05/2, A11, A13:

- 171 Os coxae
- 172 Corpus ossis ilii
- 173 Corpus ossis pubis

### A05/2, A11:

- 157b Trochlear notch
- 157c Radial notch
- 157d Coronoid process

### A05/2, A11, A13:

- 157e Tuberosity of ulnae
- 157f Head
- 157g Articular circumference
- 157h Ulnar styloid process
- 158 Radius

### A05/2, A11:

- 158a Head
- 158b Neck

### A05/2, A11, A13:

- 158c Shaft

### A05/2, A11:

- 158d Articular circumference

### A05/2, A11, A13:

- 158e Radial tuberosity
- 158f Ulnar notch
- 158g Radial styloid process
- 158h Carpal articular surface
- 158i Posterior surface
- 158k Anterior surface

### A05/2, A11, A13:

- 159 Scaphoid
- 160 Lunate
- 161 Triquetrum
- 162 Pisiform
- 163 Trapezium
- 164 Trapezoid
- 165 Capitate
- 166 Hamate
- 166a Hook of hamate
- 167 Metacarpals I-V
- 167a Metacarpal of thumb
- 168 Proximal phalanx of index finger
- 168a Base of phalanx
- 168b Shaft of phalanx
- 168c Head of phalanx
- 168d Proximal phalanx of thumb
- 168e Distal phalanx of thumb
- 169 Middle phalanx of index finger
- 170 Distal phalanx of index finger

### A05/2, A11, A13:

- 171 Hip bone
- 172 Body of ilium
- 173 Body of pubis

## A05/2, A11, A13 (1000025, 1000029, 1000033)

### Insertion / Ansatz / Inserción / Insertion / Inserção / Attaccatura:

Anguli costarum V - XII

Angles of ribs 5 -12

M. iliocostalis thoracis:

Iliocostalis thoracis:

### Origin / Ursprung / Origen / origine / Origen / Origine:

Costae XII - VII

Ribs 12 - 7

### Insertion / Ansatz / Inserción / Insertion / Inserção / Attaccatura:

Costae VI - I

Ribs 6 - 1

M. iliocostalis cervicis:

Iliocostalis cervicis:

### Origin / Ursprung / Origen / origine / Origen / Origine:

Costae VII - III

Ribs 7 - 3

### Insertion / Ansatz / Inserción / Insertion / Inserção / Attaccatura:

Tubercula posteriora processuum transversorum vertebrarum cervicalium medialium

Posterior tubercles of transverse processes of middle cervical vertebrae

### Green points / Grüne Punkte / Pontos verdes / points verts / Pontos verdes / Punti verdi:

54 M. longissimus

54 Longissimus

M. longissimus thoracis:

Longissimus thoracis:

### Origin / Ursprung / Origen / origine / Origen / Origine:

Facies dorsalis ossis sacri et processus spinosi vertebrarum lumbalium et processus transversarii vertebrarum thoracicarum inferiorum

Dorsal surface of sacrum and spinous processes of lumbar vertebrae and transverse processes of inferior thoracic vertebrae

### Insertion / Ansatz / Inserción / Insertion / Inserção / Attaccatura:

Processus accessorii vertebrarum lumbalium et processus transversarii vertebrae thoracicae, costae inter angulos et tubercula

Accessory processes of lumbar vertebrae and transverse processes of thoracic vertebrae, ribs between angles and tubercles

M. longissimus cervicis:

Longissimus cervicis:

### Origin / Ursprung / Origen / origine / Origen / Origine:

Processus transversarii vertebrarum thoracicarum cranialium

Transverse processes of cranial thoracic vertebrae

### Insertion / Ansatz / Inserción / Insertion / Inserção / Attaccatura:

Tubercula posteriora processuum transversorum vertebrarum cervicalium superiorum et medialium

Posterior tubercles of transverse processes of superior and middle cervical vertebrae

M. longissimus capitis:

Longissimus capitis:

### Origin / Ursprung / Origen / origine / Origen / Origine:

Processus transversarii vertebrarum thoracicarum superiorum, vertebrae cervicales mediales et inferiores

Transverse processes of superior thoracic vertebrae, middle and inferior cervical vertebrae

### Insertion / Ansatz / Inserción / Insertion / Inserção / Attaccatura:

Processus mastoideus ossis temporalis

Mastoid process of temporal bone

55a M. spinalis thoracis

55a Spinalis thoracis

55b M. spinalis cervicis

55b Spinalis cervicis

55c M. spinalis capitis

55c Spinalis capitis

56 Mm. multifidi

56 Multifidus

57 M. pectoralis major

57 Pectoralis major

57a Pars claviculæ

57a Clavicular head

57b Pars sternocostalis

57b Sternocostal head

57c Pars abdominalis

57c Abdominal part

**A05/2, A11, A13** (1000025, 1000029, 1000033)

58	M. pectoralis minor	58	Pectoralis minor
59	M. subclavius	59	Subclavius
60	M. serratus posterior inferior	60	Serratus posterior inferior
61	Mm. intercostales externi	61	External intercostal muscle
62	Mm. intercostales interni	62	Internal intercostal muscle
63	M. transversus thoracis	63	Transversus thoracis
64	M. rectus abdominis	64	Rectus abdominis
66	M. obliquus externus abdominis	66	External oblique
67	M. obliquus internus abdominis	67	Internal oblique
68	M. transversus abdominis	68	Transversus abdominis
69	M. quadratus lumborum	69	Quadratus lumborum
70	M. coccygeus	70	Coccygeus

**Cingulum membri superioris / Shoulder Girdle / Schultergürtel / Cintura escapular / Ceinture scapulaire / Cinto escapular / Cingolo scapolare**

<b>A05/2, A11, A13:</b>		<b>A05/2, A11, A13:</b>	
72	M. deltoideus	72	Deltoid
73	M. supraspinatus	73	Supraspinatus
74	M. infraspinatus	74	Infraspinatus
75	M. teres minor	75	Teres minor
76	M. teres major	76	Teres major
77	M. subscapularis	77	Subscapularis
78	M. biceps brachii	78	Biceps brachii
78a	Caput longum	78a	Long head
78b	Caput breve	78b	Short head
79	M. coracobrachialis	79	Coracobrachialis

**Pars libera membri superioris / Free Part of upper limb / Armskelett / Esqueleto del brazo / Squelette du bras / Esqueleto do braço / Scheletro del braccio**

<b>A05/2, A11, A13:</b>		<b>A05/2, A11, A13:</b>	
80	M. brachialis	80	Brachialis
81	M. triceps brachii	81	Triceps brachii
81a	Caput longum	81a	Long head
81b	Caput laterale	81b	Lateral head
81c	Caput mediale	81c	Medial head
82	M. anconeus	82	Anconeus
83	M. pronator teres	83	Pronator teres
83a	Caput humerale	83a	Humeral head
83b	Caput ulnare	83b	Ulnar head
84	M. brachioradialis	84	Brachioradialis
85	M. extensor carpi radialis longus	85	Extensor carpi radialis longus
86	M. extensor carpi radialis brevis	86	Extensor carpi radialis brevis
87	M. extensor digitorum	87	Extensor digitorum
88	M. extensor digiti minimi	88	Extensor digiti minimi
89	M. extensor carpi ulnaris	89	Extensor carpi ulnaris
89a	Caput humerale	89a	Humeral head
89b	Caput ulnare	89b	Ulnar head
90	M. flexor carpi radialis	90	Flexor carpi radialis
91	M. palmaris longus	91	Palmaris longus
92	M. flexor carpi ulnaris	92	Flexor carpi ulnaris
92a	Caput humerale	92a	Humeral head
92b	Caput ulnare	92b	Ulnar head
93	M. flexor digitorum superficialis	93	Flexor digitorum superficialis

**A05/2, A11, A13** (1000025, 1000029, 1000033)

<b>A05/2, A11, A13:</b>	
154	Scapula
154a	Spina scapulae
154b	Acromion
154c	Fossa supraspinata
154d	Fossa infraspinata
154e	Angulus superior
154f	Angulus inferior
154g	Margo lateralis
<b>A05/2, A11:</b>	
154h	Tuberculum infraglenoidale
154i	Cavitas glenoidalis
<b>A05/2, A11, A13:</b>	
154k	Processus coracoideus
154l	Margo medialis
154m	Facies costalis
154n	Incisure scapulae
155	Clavicula
<b>A05/2, A11:</b>	
155a	Tuberculum conoideum
155b	Extremitas acromialis
<b>A05/2, A11, A13:</b>	
155c	Extremitas sternalis

<b>A05/2, A11, A13:</b>	
154	Scapula
154a	Spine of scapula
154b	Acromion
154c	Supraspinous fossa
154d	Infraspinous fossa
154e	Superior angle
154f	Inferior angle
154g	Lateral border
<b>A05/2, A11:</b>	
154h	Infraglenoid tubercle
154i	Glenoid cavity
<b>A05/2, A11, A13:</b>	
154k	Coracoid process
154l	Medial border
154m	Costal surface
154n	Suprascapular notch
155	Clavicle
<b>A05/2, A11:</b>	
155a	Conoid tubercle
155b	Acromial end
<b>A05/2, A11, A13:</b>	
155c	Sternal end

**Pars libera membri superioris / Free Part of upper limb / Armskelett / Esqueleto del brazo / Squelette du bras / Esqueleto do braço / Scheletro del braccio**

<b>A05/2, A11, A13:</b>		<b>A05/2, A11, A13:</b>	
156	Humerus	156	Humerus
156a	Caput humeri	156a	Head
<b>A05/2, A11:</b>		<b>A05/2, A11:</b>	
156b	Collum anatomicum	156b	Anatomical neck
<b>A05/2, A11, A13:</b>		<b>A05/2, A11, A13:</b>	
156c	Corpus humeri	156c	Shaft of humerus
156d	Tuberculum majus	156d	Greater tubercle
156e	Tuberculum minus	156e	Lesser tubercle
156f	Sulcus intertubercularis	156f	Intertubercular sulcus
156g	Tuberositas deltoidea	156g	Deltoid tuberosity
156h	Facies anteromedialis	156h	Anteromedial surface
156i	Facies anterolateralis	156i	Anterolateral surface
<b>A05/2, A11:</b>		<b>A05/2, A11:</b>	
156k	Fossa olecrani	156k	Olecranon fossa
156l	Fossa coronoidea	156l	Coronoid fossa
156m	Fossa radialis	156m	Radial fossa
156n	Epicondylus medialis	156n	Medial epicondyle
156o	Sulcus nervi ulnaris	156o	Groove of ulnar nerve
156p	Epicondylus lateralis	156p	Lateral epicondyle
156q	Capitulum humeri	156q	Capitulum
156r	Trochlea humeri	156r	Trochlea
<b>A05/2, A11, A13:</b>		<b>A05/2, A11, A13:</b>	
157	Ulna	157	Ulna
157a	Olecranon	157a	Olecranon

## A05/2, A11, A13 (1000025, 1000029, 1000033)

**Columna vertebralis et Thorax / Vertebral column and Thorax / Wirbelsäule und Brustkorb / Columna vertebral y caja torácica / Colonne vertébrale et thorax / Coluna vertebral e tórax / Colonna vertebrale e gabbia toracica**

### A05/2, A11, A13:

CI-CVII Vertebrae cervicales  
ThI-ThXII Vertebrae thoracicae  
LI-LV Vertebrae lumbales  
142 Atlas  
142a Arcus anterior atlantis  
142b Tuberculum anterius  
142c Arcus posterior atlantis  
142d Sulcus arteriae vertebralis  
142e Tuberculum posterius  
142f Processus transversus  
143 Axis  
143a Dens axis  
146 Vertebra lumbalis  
146a Corpus vertebrae  
146b Arcus vertebrae  
146c Processus spinosus  
146d Processus articularis inferior  
146e Processus costalis  
146f Processus mammillaris  
147 Os sacrum  
147a Promontorium  
147b Tuberositas ossis sacri  
147c Foramina sacralia anteriora  
147d Lineae transversae  
147e Foramina sacralia posteriora  
147f Crista sacralis mediana  
147g Crista sacralis medialis  
147h Crista sacralis lateralis  
147i Hiatus sacralis  
147k Processus articularis superior  
148 Os coccygis  
148a Cornu coccygeum  
148b Vertebrae coccygeae I-IV  
149 Costae  
149a Caput costae  
149b Collum costae  
149c Tuberculum costae  
149d Tuberculum musculi scaleni anterioris  
149e Facies articularis tuberculi costae  
149f Angulus costae  
149g Corpus costae  
150 Sulcus costae  
153 Sternum  
153a Manubrium sterni  
153b Incisura jugularis  
153c Incisura clavicularis  
153d Incisura costalis II  
153e Angulus sterni, synchondrosis sternalis  
153f Corpus sterni  
153g Processus xiphoideus

### A05/2, A11, A13:

CI-CVII Cervical vertebrae  
ThI-ThXII Thoracic vertebrae  
LI-LV Lumbar vertebrae  
142 Atlas  
142a Anterior arch  
142b Anterior tubercle  
142c Posterior arch  
142d Groove for vertebral artery  
142e Posterior tubercle  
142f Transverse process  
143 Axis  
143a Dens  
146 Lumbar vertebra  
146a Vertebral body  
146b Vertebral arch  
146c Spinous process  
146d Inferior articular process  
146e Costal process  
146f Mammillary process  
147 Sacrum  
147a Promontory  
147b Sacral tuberosity  
147c Anterior sacral foramina  
147d Transverse ridges  
147e Posterior sacral foramina  
147f Median sacral crest  
147g Intermediate sacral crest  
147h Lateral sacral crest  
147i Sacral hiatus  
147k Superior articular process  
148 Coccyx  
148a Coccygeal cornu  
148b Coccygeal vertebrae I-IV  
149 Ribs  
149a Head  
149b Neck  
149c Tubercle  
149d Scalene tubercle  
149e Articular facet  
149f Angle  
149g Body  
150 Costal groove  
153 Sternum  
153a Manubrium of sternum  
153b Jugular notch  
153c Clavicular notch  
153d Costal notch II  
153e Sternal angle, sternal synchondrosis  
153f Body of sternum  
153g Xiphoid process

## A05/2, A11, A13 (1000025, 1000029, 1000033)

93a Caput humeroulnare  
93b Caput radiale  
94 M. flexor digitorum profundus  
95 M. flexor pollicis longus  
96 M. pronator quadratus  
97 M. supinator  
98 M. abductor pollicis longus  
99 M. extensor pollicis brevis  
100 M. extensor pollicis longus  
101 M. extensor indicis

93a Humero-ulnar head  
93b Radial head  
94 Flexor digitorum profundus  
95 Flexor pollicis longus  
96 Pronator quadratus  
97 Supinator  
98 Abductor pollicis longus  
99 Extensor pollicis brevis  
100 Extensor pollicis longus  
101 Extensor indicis

### Manus / Hand / Hand / Mano / Main / Mão / Mano

#### A05/2, A11, A13:

102 M. abductor pollicis brevis  
103 M. flexor pollicis brevis  
104 M. opponens pollicis  
105 M. adductor pollicis, caput obliquum  
105a M. adductor pollicis, caput transversum  
106 M. abductor digiti minimi  
107 M. flexor digiti minimi brevis  
108 M. opponens digiti minimi  
109 Mm. interossei dorsales  
110 Mm. interossei palmares

#### A05/2, A11, A13:

102 Abductor pollicis brevis  
103 Flexor pollicis brevis  
104 Opponens pollicis  
105 Adductor pollicis, Oblique head  
105a Adductor pollicis, Transverse head  
106 Abductor digiti minimi  
107 Flexor digiti minimi brevis  
108 Opponens digiti minimi  
109 Dorsal interossei  
110 Palmar interossei

#### A05/2, A11, A13:

111 M. iliopsoas  
111a M. iliacus  
111b M. psoas major  
112 M. gluteus maximus  
113 M. gluteus medius  
114 M. gluteus minimus  
115 M. tensor fasciae latae  
116 M. piriformis  
117 M. obturatorius internus  
118 M. gemellus superior  
119 M. gemellus inferior  
120 M. quadratus femoris  
121 M. sartorius

#### A05/2, A11, A13:

111 Iliopsoas  
111a Iliacus  
111b Psoas major  
112 Gluteus maximus  
113 Gluteus medius  
114 Gluteus minimus  
115 Tensor fasciae latae  
116 Piriformis  
117 Obturator internus  
118 Gemellus superior  
119 Gemellus inferior  
120 Quadratus femoris  
121 Sartorius

#### A05/2, A11, A13:

122 Ligamentum patellae (M. quadriceps femoris)  
122a M. rectus femoris  
122b M. vastus lateralis  
122c M. vastus intermedius  
122d M. vastus medialis  
123 M. articularis genus  
124 M. pectineus  
125 M. adductor longus  
126 M. adductor brevis

#### A05/2, A11, A13:

122 Patellar ligament (Quadriceps femoris)  
122a Rectus femoris  
122b Vastus lateralis  
122c Vastus intermedius  
122d Vastus medialis  
123 Articularis genus  
124 Pectineus  
125 Adductor longus  
126 Adductor brevis

**A05/2, A11, A13** (1000025, 1000029, 1000033)

127	M. adductor magnus	127	Adductor magnus
128	M. gracilis	128	Gracilis
129	M. obturatorius externus	129	Obturator externus
130	M. biceps femoris	130	Biceps femoris
130a	Caput longum	130a	Long head
130b	Caput breve	130b	Short head
131	M. semitendinosus	131	Semitendinosus
132	M. semimembranosus	132	Semimembranosus
133	M. tibialis anterior	133	Tibialis anterior
134	M. extensor digitorum longus	134	Extensor digitorum longus
135	M. fibularis tertius (M. peroneus tertius)	135	Fibularis tertius (Peroneus tertius)
136	M. extensor hallucis longus	136	Extensor hallucis longus
137	M. fibularis longus (M. peroneus longus)	137	Fibularis longus (Peroneus longus)
138	M. fibularis brevis (M. peroneus brevis)	138	Fibularis brevis (Peroneus brevis)
139	M. triceps surae	139	Triceps surae
139a	M. gastrocnemius, caput laterale	139a	Gastrocnemius, lateral head
139b	M. gastrocnemius, caput mediale	139b	Gastrocnemius, medial head
139c	M. soleus	139c	Soleus
140	M. plantaris	140	Plantaris
141	M. popliteus	141	Popliteus
142	M. tibialis posterior	142	Tibialis posterior
143	M. flexor digitorum longus	143	Flexor digitorum longus
144	M. flexor hallucis longus	144	Flexor hallucis longus

**A05/2, A11, A13:**

145	M. extensor hallucis brevis	145	Extensor hallucis brevis
146	M. extensor digitorum brevis	146	Extensor digitorum brevis
147	M. abductor hallucis	147	Abductor hallucis
148	M. flexor hallucis brevis	148	Flexor hallucis brevis
149	M. adductor hallucis	149	Adductor hallucis
149a	Caput obliquum	149a	Oblique head
149b	Caput transversum	149b	Transverse head
150	M. abductor digiti minimi	150	Abductor digiti minimi
151	M. flexor digiti minimi brevis	151	Flexor digiti minimi brevis
152	M. flexor digitorum brevis	152	Flexor digitorum brevis
153	M. quadratus plantae (M. flexor accessorius)	153	Quadratus plantae (Flexor accessorius)
154	Mm. interossei dorsales	154	Dorsal interossei
155	Mm. interossei plantares	155	Plantar interossei

**Pelvis / Pelvis / Becken / Pelvis / Bassin / Pelve / Bacino****A05/2, A11, A13:**

156	M. transversus perinei profundus	156	Deep transverse perineal muscle
157	M. transversus perinei superficialis	157	Superficial transverse perineal muscle
158	M. ischiocavernosus	158	Ischiocavernosus
159	M. levator ani	159	Levator ani

**A05/2, A11, A13** (1000025, 1000029, 1000033)

100	Incisura nasalis	100	Nasal notch
101	Spina nasalis anterior	101	Anterior nasal spine
102	Tuber maxillae	102	Maxillary tuberosity
103	Processus palatinus maxillae	103	Palatine process of maxilla
104	Os incisivum	104	Incisive bone
105	Processus alveolaris maxillae	105	Alveolar process of maxilla
106	Os palatinum	106	Palatine bone
107	Lamina horizontalis ossis palatini	107	Horizontal plate of palatine bone
108	Os zygomaticum	108	Zygomatic bone
109	Facies temporalis ossis zygomatici	109	Temporal surface of zygomatic bone
110	Processus zygomaticus	110	Zygomatic process
111	Foramen zygomaticoorbitale	111	Zygomatico-orbital foramen
112	Foramen zygomaticofaciale	112	Zygomaticofacial foramen
113	Foramen zygomaticotemporale	113	Zygomaticotemporal foramen
114	Mandibula	114	Mandible
115	Corpus mandibulae	115	Body of mandible
116	Basis mandibulae	116	Base of mandible
117	Protuberantia mentalis	117	Mental protuberance
117a	Tuberculum mentale	117a	Mental tubercle
118	Spina mentalis	118	Mental spine
119	Foramen mentale	119	Mental foramen
120	Linea obliqua	120	Oblique line
121	Fossa digastrica	121	Digastric fossa
122	Linea mylohyoidea	122	Mylohyoid line
123	Fovea sublingualis	123	Sublingual fossa
124	Fovea submandibularis	124	Submandibular fossa
125	Pars alveolaris	125	Alveolar part
125a	Arcus alveolaris	125a	Alveolar arch
126	Juga alveolaria	126	Alveolar yokes
127	Septa interalveolaria	127	Interalveolar septa
128	Ramus mandibulae	128	Ramus of mandible
129	Angulus mandibulae	129	Angle of mandible
130	Caput mandibulae	130	Head of mandible
131	Collum mandibulae	131	Neck of mandible
132	Fovea pterygoidea	132	Pterygoid fovea
133	Processus coronoideus	133	Coronoid process
134	Incisura mandibulae	134	Mandibular notch
135	Foramen mandibulae	135	Mandibular foramen
136	Lingula mandibulae	136	Lingula
138	Sulcus mylohyoideus	138	Mylohyoid groove
139	Os hyoideum	139	Hyooid bone
139a	Cornu minus	139a	Lesser horn
139b	Cornu majus	139b	Greater horn



**A05/2, A11, A13** (1000025, 1000029, 1000033)

17	M. pterygoideus lateralis	17	Lateral pterygoid
18	M. pterygoideus medialis	18	Medial pterygoid
19	Platysma	19	Platysma
20	M. sternocleidomastoideus	20	Sternocleidomastoid
21	M. splenius capitis	21	Splenius capitis
23	M. digastricus	23	Digastric
24	M. occipitofrontalis, venter occipitalis	24	Occipitofrontalis, frontal belly
25	M. trapezius	25	Trapezius
26	M. semispinalis capitis	26	Semispinalis capitis
27	M. rectus capitis posterior minor	27	Rectus capitis posterior minor
28	M. obliquus capitis superior	28	Obliquus capitis superior
29	M. rectus capitis posterior major	29	Rectus capitis posterior major
30	M. rectus capitis lateralis	30	Rectus capitis lateralis
31	M. rectus capitis anterior	31	Rectus capitis anterior
32	M. longus capitis	32	Longus capitis
33a	M. styloglossus	33a	Styloglossus
33b	M. stylohyoideus	33b	Stylohyoid
33c	M. stylopharyngeus	33c	Stylopharyngeus
34	M. levator veli palatini	34	Levator veli palatini
35	M. tensor veli palatini	35	Tensor veli palatini
36	M. mylohyoideus	36	Mylohyoid
37a	M. genioglossus	37a	Genioglossus
37b	M. hyoglossus	37b	Hyoglossus
37c	M. constrictor pharyngis medius	37c	Middle constrictor
38	M. geniohyoideus	38	Geniohyoid

**Columna vertebralis et Thorax / Vertebral column and Thorax / Wirbelsäule und Brustkorb / Columna vertebral y caja torácica / Colonne vertébrale et thorax / Coluna vertebral e tórax / Colonna vertebrale e gabbia toracica****A05/2, A11, A13:****A05/2, A11, A13:**

39	M. sternohyoideus	39	Sternohyoid
40	M. omohyoideus	40	Omohyoid
41	M. sternothyroideus	41	Sternothyroid
42	M. thyrohyoideus	42	Thyrohyoid
43	M. obliquus capitis inferior	43	Obliquus capitis inferior
44	M. splenius cervicis	44	Splenius cervicis
45	M. longus colli	45	Longus colli
46a	M. scalenus anterior	46a	Scalenus anterior
46b	M. scalenus medius	46b	Scalenus medius
46c	M. scalenus posterior	46c	Scalenus posterior
47	M. latissimus dorsi	47	Latissimus dorsi
48	M. rhomboideus major	48	Rhomboid major
49	M. rhomboideus minor	49	Rhomboid minor
50	M. levator scapulae	50	Levator scapulae
51	M. serratus anterior	51	Serratus anterior
52	M. serratus posterior superior	52	Serratus posterior superior

**Yellow points / Gelbe Punkte / Puntos amarillos / points jaunes / Pontos amarelos / Puntii gialli:**

53	M. iliocostalis	53	Iliocostalis
	M. iliocostalis lumborum:		Iliocostalis lumborum:

**Origin / Ursprung / Origen / origine / Origem / Origine:**

Facies dorsalis ossis sacri et labium externum cristae iliaca	Dorsal surface of sacrum and outer lip of iliac crest
--	--

**A05/2, A11, A13** (1000025, 1000029, 1000033)

174	Corpus ossis ischii	174	Body of ischium
175	Crista iliaca	175	Iliac crest
175a	Labium externum	175a	Outer lip
175b	Linea intermedia	175b	Intermediate zone
175c	Labium internum	175c	Inner lip
175d	Spina iliaca anterior superior	175d	Anterior superior iliac spine
175e	Spina iliaca anterior inferior	175e	Anterior inferior iliac spine
175f	Spina iliaca posterior superior	175f	Posterior superior iliac spine
175g	Spina iliaca posterior inferior	175g	Posterior inferior iliac spine
175h	Tuberositas iliaca	175h	Iliac tuberosity
176	Fossa iliaca	176	Iliac fossa
177	Linea glutea anterior	177	Anterior gluteal line
178	Linea glutea inferior	178	Inferior gluteal line
179	Linea arcuata	179	Arcuate line
<b>A05/2, A11:</b>			
180	Facies lunata	180	Lunate surface
180a	Incisura acetabuli	180a	Acetabular notch
180b	Fossa acetabuli	180b	Acetabular fossa
<b>A05/2, A11, A13:</b>			
181	Spina ischiadica	181	Ischial spine
182	Tuber ischiadicum	182	Ischial tuberosity
183	Foramen obturatum	183	Obturator foramen
184	Incisura ischiadica major	184	Greater sciatic notch
185	Incisura ischiadica minor	185	Lesser sciatic notch
186	Tuberculum pubicum	186	Pubic tubercle
187	Pecten ossis pubis	187	Pecten pubis
188	Eminentia iliopubica	188	Iliopubic ramus

**A05/2, A11, A13:****A05/2, A11, A13:**

189	Femur	189	Femur
<b>A05/2, A11:</b>			
189a	Caput femoris	189a	Head
189b	Fovea capitis femoris	189b	Fovea for ligament of head
189c	Collum femoris	189c	Neck
<b>A05/2, A11, A13:</b>			
189d	Trochanter major	189d	Greater trochanter
<b>A05/2, A11:</b>			
189e	Fossa trochanterica	189e	Trochanteric fossa
<b>A05/2, A11, A13:</b>			
189f	Linea intertrochanterica	189f	Intertrochanteric line
189g	Crista intertrochanterica	189g	Intertrochanteric crest
189h	Trochanter minor	189h	Lesser trochanter
189i	Linea pectinea	189i	Pectineal line
189k	Linea aspera	189k	Linea aspera
189l	Facies poplitea	189l	Popliteal surface
189m	Condylus medialis	189m	Medial condyle
189n	Epicondylus medialis	189n	Medial epicondyle
189o	Condylus lateralis	189o	Lateral condyle
189p	Epicondylus lateralis	189p	Lateral epicondyle
189q	Facies patellaris	189q	Patellar surface
189r	Fossa intercondylaris	189r	Intercondylar fossa

## A05/2, A11, A13 (1000025, 1000029, 1000033)

**A05/2, A11:**  
190 Patella  
190a Basis patellae  
190b Apex patellae  
190c Facies anterior  
**A05/2, A11, A13:**  
190d Facies articularis  
191 Tibia  
191a Condylus medialis  
191b Condylus lateralis  
191c Facies articularis fibularis  
**A05/2, A11:**  
191d Tuberculum intercondylare mediale  
191e Tuberculum intercondylare laterale  
191f Area intercondylaris anterior  
191g Area intercondylaris posterior  
**A05/2, A11, A13:**  
191h Foramen nutricium  
**A05/2, A11:**  
191i Tuberositas tibiae  
**A05/2, A11, A13:**  
191k Facies medialis  
191l Facies lateralis  
191m Facies posterior  
191n Linea musculi solei  
191o Margo medialis  
191p Margo anterior  
191q Margo interosseus  
191r Malleolus medialis  
191s Sulcus malleolaris  
191t Incisura fibularis  
191u Facies articularis inferior  
191w Facies articularis malleoli medialis  
192 Fibula  
192a Caput fibulae  
192b Facies articularis capitis fibulae  
192c Apex capitis fibulae  
192d Crista medialis  
192e Margo interosseus  
192f Margo anterior  
192g Margo posterior  
192h Facies medialis  
192i Facies lateralis  
192k Facies posterior  
192l Malleolus lateralis  
**A05/2:**  
192m Facies articularis malleoli lateralis  
**A05/2, A11, A13:**  
192n Fossa malleoli lateralis

### Pes / Foot / Fuß / Pie / Pé / Pied / Piede

**A05/2, A11, A13:**  
193 Talus  
193a Caput tali

**A05/2, A11:**  
190 Patella  
190a Base of patella  
190b Apex of patella  
190c Anterior surface  
**A05/2, A11, A13:**  
190d Articular surface  
191 Tibia  
191a Medial condyle  
191b Lateral condyle  
191c Fibular articular facet  
**A05/2, A11:**  
191d Medial intercondylar tubercle  
191e Lateral intercondylar tubercle  
191f Anterior intercondylar area  
191g Posterior intercondylar area  
**A05/2, A11, A13:**  
191h Nutrient foramen  
**A05/2, A11:**  
191i Tibial tuberosity  
**A05/2, A11, A13:**  
191k Medial surface  
191l Lateral surface  
191m Posterior surface  
191n Soleal line  
191o Medial border  
191p Anterior border  
191q Interosseous border  
191r Medial malleolus  
191s Malleolar groove  
191t Fibular notch  
191u Inferior articular surface  
191w Articular facet  
192 Fibula  
192a Head  
192b Articular facet  
192c Apex of head  
192d Medial crest  
192e Interosseous border  
192f Anterior border  
192g Posterior border  
192h Medial surface  
192i Lateral surface  
192k Posterior surface  
192l Lateral malleolus  
**A05/2:**  
192m Articular facet  
**A05/2, A11, A13:**  
192n Malleolar fossa

**A05/2, A11, A13:**  
193 Talus  
193a Head

## A05/2, A11, A13 (1000025, 1000029, 1000033)

193b Collum tali  
193c Corpus tali  
193d Trochlea tali  
193e Processus lateralis tali  
193f Processus posterior tali  
194 Calcaneus  
194a Tuber calcanei  
194b Processus medialis tuberis calcanei  
194c Processus lateralis tuberis calcanei  
194d Sulcus tendinis musculi flexoris hallucis longi  
194e Sustentaculum tali  
194f Trochlea fibularis  
195 Os naviculare  
195a Tuberositas ossis navicularis  
196 Os cuneiforme mediale  
197 Os cuneiforme intermedium  
198 Os cuneiforme laterale  
199 Os cuboideum  
199a Tuberositas ossis cuboidei  
199b Sulcus tendinis musculi fibularis longi  
200 Ossa metatarsi I-V  
200a Basis ossis metatarsi  
200b Corpus ossis metatarsi  
200c Caput ossis metatarsi  
201 Tuberositas ossis metatarsi primi (I)  
202 Tuberositas ossis metatarsi quinti (V)  
203 Phalanx proximalis  
204 Phalanx media  
205 Phalanx distalis  
206 Ossa sesamoidea

193b Neck  
193c Body  
193d Trochlea of tali  
193e Lateral process  
193f Posterior process  
194 Calcaneus  
194a Calcaneal tuberosity  
194b Medial process  
194c Lateral process  
194d Groove for tendon of flexor hallucis longus  
194e Sustentaculum tali  
194f Fibular trochlea  
195 Navicular  
195a Tuberosity  
196 Medial cuneiform  
197 Intermediate cuneiform  
198 Lateral cuneiform  
199 Cuboid  
199a Tuberosity  
199b Groove for tendon of fibularis longus  
200 Metatarsals I-V  
200a Base  
200b Shaft  
200c Head  
201 Tuberosity of first metatarsal bone (I)  
202 Tuberosity of fifth metatarsal bone (V)  
203 Proximal phalanx  
204 Middle phalanx  
205 Distal phalanx  
206 Sesamoid bones

### MUSCULI / MUSCLES / MUSKELN / MÚSCULOS / MUSCLES / MÚSCULOS / MUSCOLI

**Origins: red, Insertions: blue / Ursprünge: rot, Ansätze: blau / Orígenes: rojo, Inserciones: azul / Origines : rouge, Insertions : bleu / Origens: vermelho, Inserções: azul / Origini rosse, Attaccature blu**

### Cranium / Skull / Schädel / Cráneo / Crânio / Crâne / Cranio

**A05/2, A11, A13:**  
1 M. temporalis  
2 M. corrugator supercilii  
3 M. orbicularis oculi  
3a Pars orbitalis  
3b Pars profunda  
4 M. nasalis  
5 M. depressor septi nasi  
6 M. levator labii superioris alaeque nasi  
7 M. zygomaticus major  
8 M. zygomaticus minor  
10 M. levator anguli oris  
11 M. buccinator  
12 M. masseter  
14 M. depressor anguli oris  
15 M. depressor labii inferioris  
16 M. mentalis

**A05/2, A11, A13:**  
1 Temporalis  
2 Corrugator supercilii  
3 Orbicularis oculi  
3a Orbital part  
3b Deep part  
4 Nasalis  
5 Depressor septi nasi  
6 Levator labii superioris alaeque nasi  
7 Zygomaticus major  
8 Zygomaticus minor  
10 Levator anguli oris  
11 Buccinator  
12 Masseter  
14 Depressor anguli oris  
15 Depressor labii inferioris  
16 Mentalis